

# Place du traitement oral dans la prise en charge de la leishmaniose cutanée



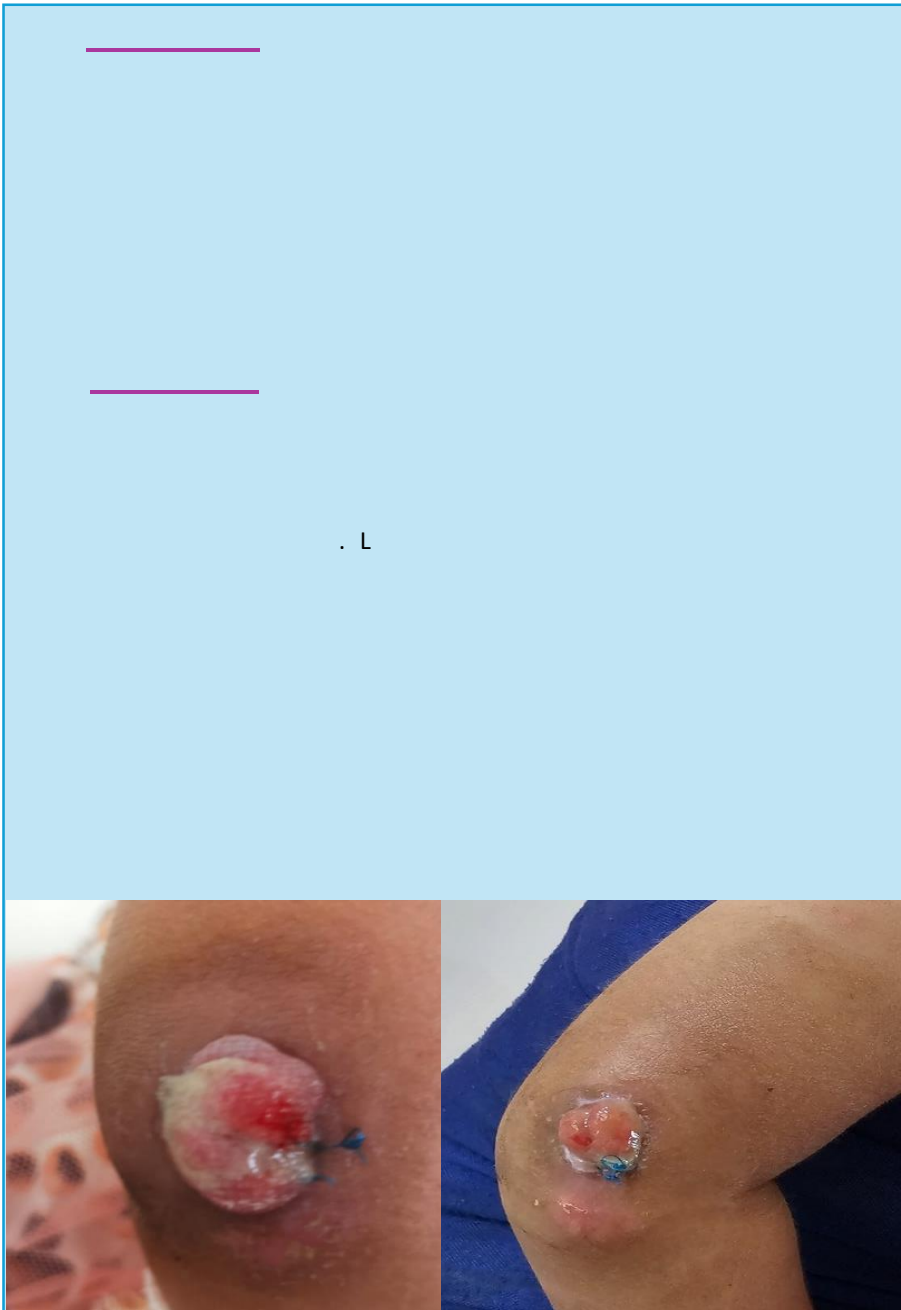

Illustration of a mosquito, the vector for cutaneous leishmaniasis.

d.



Two clinical photographs of cutaneous leishmaniasis lesions. The left image shows a red, ulcerated lesion on a person's face. The right image shows a red, ulcerated lesion on a person's arm.